

## British Journal of Medicine & Medical Research 9(9): 1-5, 2015, Article no.BJMMR.17963 ISSN: 2231-0614



# **SCIENCEDOMAIN** international

www.sciencedomain.org

# **Bipronged Inverted Impacted Third Molar-A CBCT Analysis**

Supratim Tripathi<sup>1\*</sup>, Ramesh Chandra<sup>1</sup>, Payal Tripathi<sup>1</sup>, Hena Rahman<sup>1</sup> Shailja Singh<sup>1</sup>, Manjusha Mohan<sup>1</sup> and Om Prakash Dubev<sup>1</sup>

<sup>1</sup>Career Post Graduate Institute of Dental Sciences, Lucknow, Uttar Pradesh, India.

#### Authors' contributions

This work was carried out in collaboration between all authors. Author ST designed the study, performed the statistical analysis, wrote the protocol, and wrote the first draft of the manuscript. Authors RC, PT, HR, SS and MM managed the analyses of the study. Author OPD managed the literature searches. All authors read and approved the final manuscript.

#### **Article Information**

DOI: 10.9734/BJMMR/2015/17963

(1) Emad Tawfik Mahmoud Daif, Professor of Oral & Maxillofacial Surgery, Cairo University, Egypt. (2) Ibrahim El-Sayed M. El-Hakim, Ain Shams University, Egypt and Riyadh College of Dentistry and Pharmacy, Riyadh, Saudi Arabia.

> (3) Costas Fourtounas, Faculty of Medicine, School of Health Sciences, University of Thessaly, Greece. Reviewers:

(1) Anonymous, University of Trás-os-Montes e Alto Douro, Portugal.

(2) Maen Mahfouz, Orthodontics and Pediatric Dentistry Department, Arab American University Jenin, Palestine. (3) Rodrigo Crespo Mosca, São Paulo University, Brazil.

Complete Peer review History: http://sciencedomain.org/review-history/10199

Short Communication

Received 31<sup>st</sup> March 2015 Accepted 24<sup>th</sup> June 2015 Published 16<sup>th</sup> July 2015

#### **ABSTRACT**

Bilateral inverted impacted third molar is a very rare incidence. Dearth of dental arch length and space are also considered as the chief cause for tooth impaction. Reviewing the literatures, mandibular third molar was the most frequently impacted tooth, followed by the maxillary third molars, the maxillary canines and the mandibular premolars.

Keywords: Unilatral impaction; bilatral impaction; cone beam computed tomography; ortho pantomo gram.

#### 1. INTRODUCTION

Owing to impedance by the jawbone, adjacent tooth, or the thickened gingival tissues, impacted teeth cannot erupt completely into the oral cavity within the predictable period [1,2]. The inverted impaction is one of the complicated impactions<sup>1</sup>. Inverted tooth is where crown pointing downwards, root apex pointing toward the alveolar crest. Radiographs have a major role in detecting the position of impacted teeth [3]. A very few cases of inverted and impacted mandibular third molars have been reported in literature. Cone Beam Computed Tomography (CBCT) has rarely been used to confirm the presence of impacted molars. This case report describes a very rare case of inverted and impacted bilateral mandibular 3rd molars.

Position A: The highest portion of mandibular third molar is on a level with or above the occlusal plane.

Position B: The highest portion of impacted third molar is below the occlusal plane but above the cervical line of the second mandibular molar.

Position C: The highest portion of impacted mandibular third molar is below the cervical line of the second mandibular molar.

Position I: None of the crown is in the ramus of the mandible.

Position II: Less than half of the crown is in the ramus of mandible.

Position III: More than half of the crown is in the ramus [4,5].

#### 2. Case Report

A 35 year old male patient reported to the department of Conservative Dentistry And Endodontics, Career Post Graduate Institute Of Dental Sciences, Lucknow, India. Patient complained of pain with the lower right region of mouth. Intraoral periapical radiograph revealed caries with second molar of the fourth quadrant on the mesial aspect (Figs. 1 and 2).

Due to unusual proliferation of odontogenic epithelium before development of tooth germ, third molars in mandible and maxilla may develop far from their normal location [6].

Impacted third molar was seen with its mesial aspect, doubting the presence of impacted third molar bilaterally a digital Ortho Pantomo Gram was planned and it revealed the presence of the same (Fig. 3).

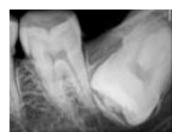

Fig. 1. Impacted molar of third quadrant

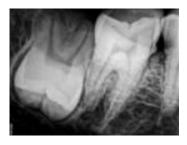

Fig. 2. Impacted molar of fourth quadrant

Root canal treatment was performed with the second molar of the fourth quadrant and final scan was done using Cone Beam Computed Topography (I-CAT).

Radiograph revealed the presence of impacted third molars in both the mandible (bilateral) and maxilla (unilateral). On keen observation it was elicited that the molars in the mandible are inverted whereas that of maxilla in normal, which made this case report a rarest one with bilateral inverted impacted third molars. The patient was informed that we can pursue it as a case report and we have the written consent of the patient with us.

#### 3. DISCUSSION

On detailed literature evaluation very few reports of inverted teeth were found. Tooth impactions can occur because of various reasons, such as:

 (i) Hard tissue abnormalities like Odontomes, soft tissue conditions such as Myxofibrous Hyperplasia and Ameloblastic Fibroma cause mechanical obstruction in the path of eruption;

- (ii) Either due to trauma or unknown reasons, which may lead to abnormal path of eruption, this may lead to impactions due to lack of space;
- (iii) Primary failure of eruption of well formed tooth may have strong genetic component or it could be an acquired condition;
- (iv) Access to inverted maxillary molars can be a problem, since the largest circumference of the tooth (crown) is opposite [7].

The many kinds of impaction include: vertical, horizontal, buccal, lingual and inverted impaction.

The presence of impacted third molar in both the third and fourth quadrant was clearly evident in the 3D construction view of both the arches. It

was clear that both sides had impacted inverted third molars and can be seen in the Postero Anterior view of the 3D Ortho Pantomo Gram.

Third molar teeth have been reported in the literature, the incidence of inverted impaction of Mandibular third molar teeth bilatral are scarce. Gold and Demby in 1973 reported the first case of inverted maxillary third molar tooth impaction [8]. Healing is deficient in these cases, this has been documented [9,10]. With the teeth being completely impacted in the bone there is evidence of bone loss. Inverted impactions should be carefully communicated to the patient [11,12]. There appears to be little literature for the extraction of pathology-free impacted third molars [13,14].

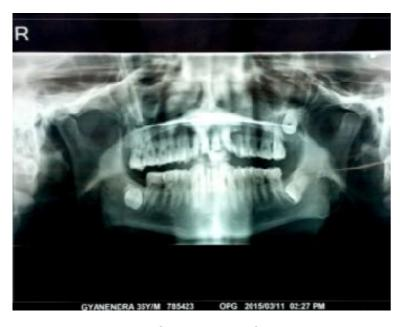

Fig. 3. Ortho Pantomo Gram

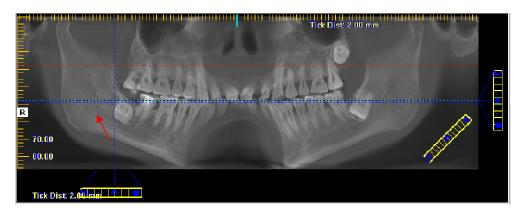

Fig. 4. Cone Beam Computed Topography (I-CAT) showing root canal treatment

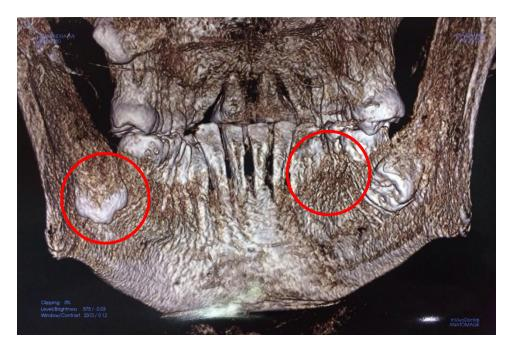

Fig. 5. 3D Construction of the skull in the Antero-Posterior view

#### 4. CONCLUSION

Literature available, has shown complications particularly depend on justification that whether the tooth follicle has pathology or is pathology-free. Pathology-free and asymptomatic cases can be treated in a conservative manner. Conservative treatment mainly involves leaving molars in the bone [15,16]. Patient's need, findings and surgeons skills are to be considered while planning the treatment protocol for impacted inverted tooth. Periodontitis and tooth decay are the main complications of impacted molars [17,18]. Hence, the impacted teeth could usually need to be surgically removed. The surgical intervention for inverted molars is more challenging than other types of impactions, thus it should be considered that if the involved tooth is normal and has no other complications than just being impacted and if the surrounding Peridontium is sound the tooth should not be extracted and it has to be salvaged.

### **ETHICAL APPROVAL**

It is not applicable.

#### **COMPETING INTERESTS**

Authors have declared that no competing interests exist.

# **REFERENCES**

- Kruger G. Oral maxillofacial surgery. (6<sup>th</sup> edn), Mosby Co. Saunders. London; 1984.
- Petterson Ellis E, Hupp J, Tucker M. Contemporary oral and maxillofacial surgery. (3<sup>rd</sup> edn), CV Mosby, Philadelphia; 1998.
- 3. Inverted and Impacted Maxillary and Mandibular 3<sup>rd</sup> Molars; a Very Rare Case. J Oral Health Comm Dent. 2008;2(1):8-9.
- 4. Ramesh Chandra, Ambrish Kaushal. Inverted and Impacted. Third Molar JOHCD. 2011;5(2). <a href="https://www.johcd.org">www.johcd.org</a>
- Inverted and impacted third molars- report of two rare cases with literature. Advances in Human Biology. 2014;4(2):1-84.
- Saleh M Alshamrani. Inverted and impacted maxillary 3<sup>rd</sup> molars; Report of 2 cases. Odonto Stomotologie Tropicale. 2001;No-94:15-17.
- 7. Agarwal GD, People's. Inverted maxillary third molar impaction- A Case Report Yuvaraj. Journal of Scientific Research. 2011;4(1).
- 8. Rare Occurrence of Inverted Maxillary Third Molar Impaction: A Case Report. J Int Oral Health. 2013;5(3):85–87.
- Kugelberg CF, Ahlstrom U, Ericson S, Hugoson A, Kvint S. Periodontal healing after impacted lower third molar surgery in

- adolescents and adults. Int J Oral Maxillofac Surg. 1991;20(1):18-25.
- 10. Anderson M. Removal of asymptomatic third molars: Indications, contraindications, risks and benefits. J Indiana Dent Assoc. 1998;77(1):41-6.
- 11. Waite PD, Reynolds RR. Surgical management of impacted third molars. Semin Orthod. 1998;4(2):113-23.
- Brakus I, Filipovic Z, Boric R, Siber S, Svegar D, et al. Analysis of impacted and retained teeth operated at the department of Oral Surgery. School of Dental Medicine, Zagreb. Coll Antropol. 2010;34: 229-233.
- Anderson M. Removal of asymptomatic third molars: Indications, contraindications, risks and benefits. J Indiana Dent Assoc. 1998;77(1):41-6.

- Song F, Landes DP, Glenny AM, Sheldon TA. Prophylactic removal of impacted third molars: An assessment of published reviews. Br Dent J. 1997;182(9):339-46.
- 15. Zuccati GC, Doldo T. Multiple impactions in an adolescent girl. Am J Orthod Dentofacial Orthop. 2010;137:163-172.
- 16. Impacted inverted teeth with their possible treatment protocols. J Maxillofac Oral Surg. 2012;11(4):455–457.
- 17. Bataineh AB, Al QM. The predisposing factors of pericoronitis of mandibular third molars in a Jordanian population. Quintessence Int. 2003;34:227-231.
- Macluskey M, Slevin M, Curran M, Nesbitt R. Indications for and anticipated difficulty of third molar surgery: A comparison between a dental hospital and a specialist high street practice. Br Dent J. 2005;199: 671-675.

© 2015 Tripathi et al.; This is an Open Access article distributed under the terms of the Creative Commons Attribution License (http://creativecommons.org/licenses/by/4.0), which permits unrestricted use, distribution, and reproduction in any medium, provided the original work is properly cited.

Peer-review history:
The peer review history for this paper can be accessed here:
http://sciencedomain.org/review-history/10199